

Melanoma

October 2022

Author: Dr Nicole A. Seebacher, Department of Oncology, University of Oxford, United Kingdom, U.K. (2022)

Previous contributors: Dr Amanda Oakley, Dermatologist (1997)

Reviewing dermatologist: Dr Ian Coulson

Edited by the DermNet content department

What is melanoma?

Melanoma, also referred to as malignant melanoma, is a potentially very serious skin cancer in which there is an uncontrolled growth of melanocytes (pigment cells).

Normal melanocytes are found in the basal layer of the epidermis (outer layer of skin). Melanocytes produce a protein called melanin, which protects skin cells by absorbing [ultraviolet \(UV\) radiation](#).

Non-cancerous growth of melanocytes results in [moles \(benign melanocytic naevi\)](#) and freckles (ephelides and lentigines). In contrast, the cancerous growth of melanocytes results in melanoma. Melanoma is described as:

[In situ](#), if a tumour is confined to the epidermis

Invasive, if a tumour has spread into the dermis

[Metastatic](#), if a tumour has spread to other tissues.

Management of melanoma is rapidly evolving. For up-to-date recommendations for the diagnosis and management of melanoma, refer to local guidelines such as the [Australian Cancer Council clinical practice guidelines](#).



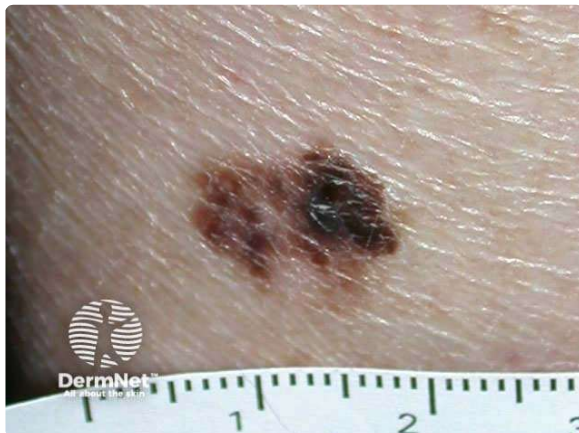

Superficial spreading malignant melanoma - irregular border, variable pigmentation, and areas of clinical regression



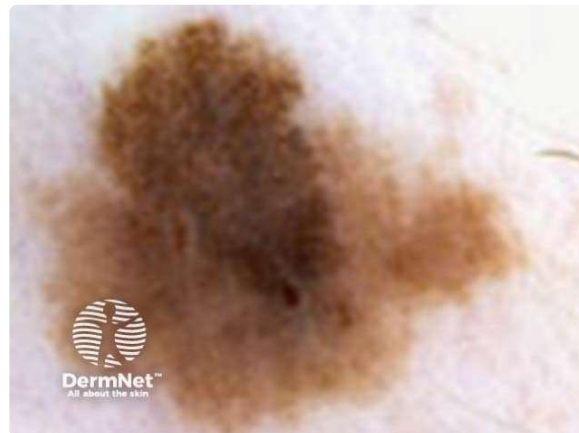

Superficial spreading malignant melanoma - an enlarging pigmented lesion with variable pigmentation, irregular edge, and asymmetry



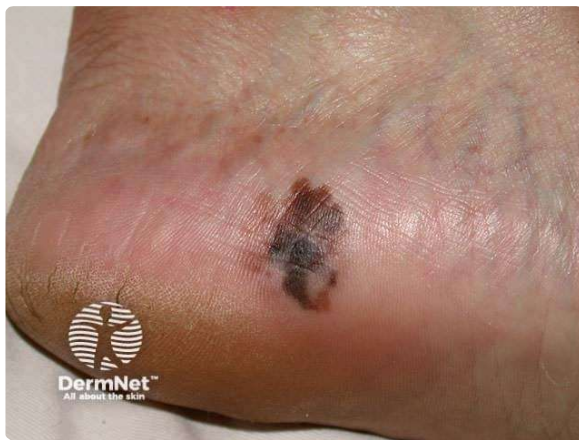

Acral lentiginous malignant melanoma – irregular edge, with variable pigmentation, asymmetry and areas of regression on the heel



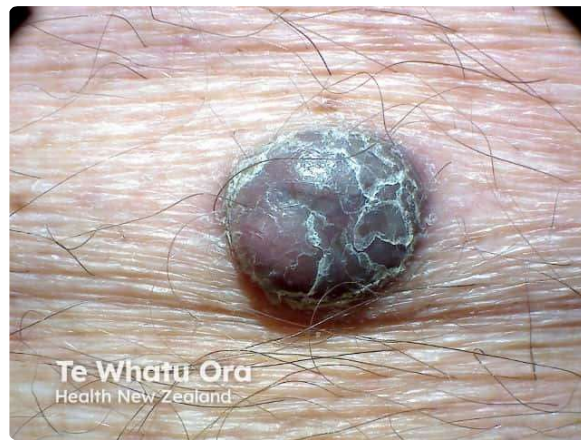

Nodular malignant melanoma in a vertical growth phase – rapidly enlarging scaly pigmented nodule



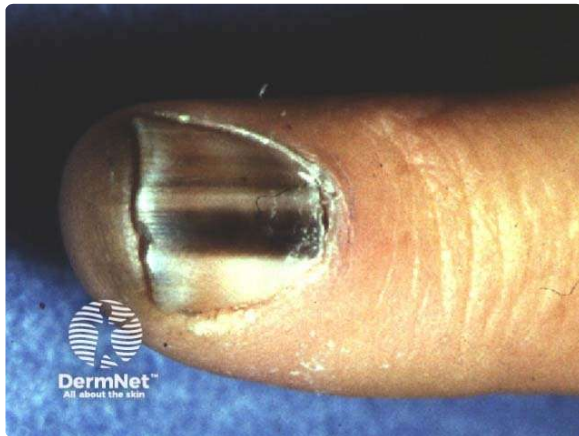

Irregular pigmented longitudinal bands in melanoma of the nail unit



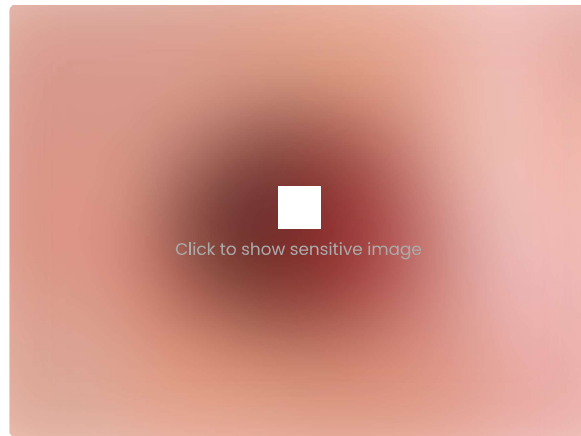

Amelanotic melanoma arising within pigmented melanoma



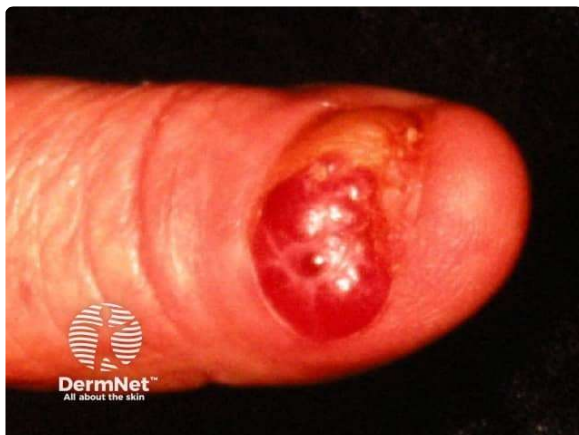

Amelanotic subungual melanoma – a red lesion arising from the nail fold that has produced destruction of the nail plate



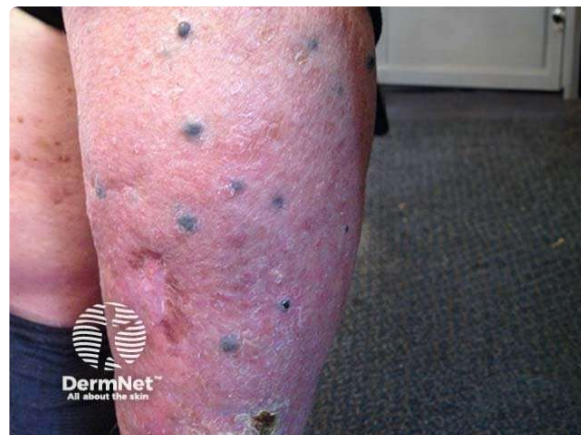

Multiple blue nodules of cutaneous metastatic malignant melanoma



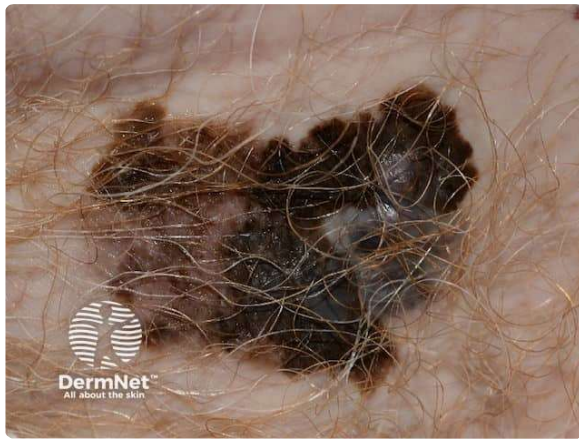

A superficial malignant melanoma – irregular and notched margin, variable and irregular pigmentation in an itchy and enlarging pigmented lesion

For more images, please see links at the bottom of the page.

Who gets melanoma?

Australia and New Zealand have the highest reported incidence and mortality of melanoma globally. About 1 in 15–18 white-skinned Australians and New Zealanders are expected to develop melanoma in their lifetime. Melanoma is the third most common cancer in Australia and New Zealand.

In 2019, there were 2,727 melanoma registrations in New Zealand. There were 362 deaths from melanoma in 2016.

Melanoma can occur in adults of any age but is very rare in children. According to the Australian Institute of Health and Welfare, in 2021:

- 7.9% of people diagnosed with melanoma were aged under 40 years
- 10.7% were aged 40–49
- 17.8% were aged 50–59
- 23.9% were aged 60–69
- 23.7% were aged 70–79
- 16% were aged 80 or older.

The mean age for melanoma diagnosis is 65.7 years among men and 62.4 years among women. Melanoma is the most common cancer diagnosed in young Australians aged 15–29 years, accounting for 15% of all cancers in this age group.

The main risk factors for developing the more common type of melanoma (eg, [superficial spreading melanoma](#)) include:

- Increasing age
- Previous invasive melanoma or [melanoma in situ](#)
- Previous [basal cell](#) or [squamous cell carcinoma](#)
- Many melanocytic naevi ([moles](#))
- Multiple (>5) [atypical naevi](#) (large or histologically dysplastic moles)
- A strong family history of melanoma with two or more first-degree relatives affected
- White/fair skin
- Parkinson disease

UV exposure
History of [sunburn](#)
Weakened immune system or cancer-prone syndromes.

These risk factors are not as relevant to rarer types of melanoma.

Although the presence of a large number of common nevi is a strong risk factor for cutaneous melanoma, the majority of melanomas arise de novo. A 2017 meta-analysis of 38 studies including over 20,000 melanomas found that only 29 percent were nevus-associated, with the rest arising de novo.

What causes melanoma?

Melanoma is thought to begin as an uncontrolled proliferation of melanin-producing cells (melanocytic stem cells) that have undergone a genetic transformation.

The cause of these cell mutations can be acquired or inherited.

Acquired 'sporadic' mutations are the most common cause of cancer. They occur from damage to a cell during a person's life. The most common cause of melanoma is overexposure to UV radiation, eg, sun exposure, sunbed use.

Germline 'inherited' mutations are passed down from the parent. Inherited (familial) melanoma is far less common (<10%). CDKN2A is a major melanoma susceptibility gene, found in 20–45% of familial melanomas in families with three or more cases. However, in recent years, a growing number of other genes have been implicated, including CDK4, MC1R, MITF, TERT, ACD, BAP1, POT1, and TERF2IP. For more information, see: [genetics of melanoma](#).

Cutaneous melanoma can arise from otherwise normal-appearing skin (in about 75% of melanomas) or from within a pre-existing mole or freckle, which starts to grow larger and change in appearance.

Precursor lesions include:

[Benign melanocytic naevus](#) (normal mole)

[Atypical or dysplastic naevus](#) (unusual-looking mole)

Atypical [lentiginous junctional naevus](#) (flat naevus in heavily sun-damaged skin) or atypical [solar lentigo](#)

Large or giant-sized [congenital melanocytic naevus](#) (brown birthmark).

Melanomas have two growth phases, radial and vertical. Most melanomas arise as superficial tumours confined to the epidermis (ie, they have a horizontal growth phase; in situ). These generally grow slowly, but at any time, further genetic changes may cause the tumour to progress to the vertical growth phase, in which the malignant cells breach the basement membrane, invading deeper tissues, resulting in invasive melanoma.

Once the melanoma cells have reached the dermis, they may spread to other tissues via the lymphatic system to the local lymph nodes or via the bloodstream to other organs such as the lungs or brain. This is known as metastatic disease or secondary spread. The chance of this happening mainly depends on how deep the cells have penetrated the skin.

Melanoma classification

Subtypes of melanoma

In 2018, the World Health Organization (WHO) revised the classification of melanoma, distinguishing them by their cumulative solar damage (CSD), anatomic site, epidemiology and mutation signatures. These now include low and high CSD melanomas, [desmoplastic melanoma](#), [Spitz melanomas](#), [acral melanomas](#), [mucosal melanomas](#), melanomas in [congenital nevus](#), melanomas in [blue nevus](#), and [uveal melanomas](#).

Conventional classification

The more traditional morphologic classification by histopathology of melanoma, includes the subtypes:

[Superficial spreading melanoma](#) (~55-60% of all melanomas)

[Nodular melanoma](#) (~10-15% of all melanomas)

[Lentigo maligna melanoma and lentiginous melanoma](#) (in sun-damaged sites) (~10-15% of all melanomas)

[Acral lentiginous melanoma](#) (on soles of feet, palms of hands or nails; <5% of all melanomas).

Less common variants include:

[Desmoplastic melanoma](#) (~1-2% of all melanomas)

[Amelanotic melanoma](#) (~2-20% of all melanomas)

[Spitzoid melanoma](#)

[Mucosal melanoma](#)

[Spindle cell melanoma](#)

[Ocular \(eye\) melanoma.](#)

Combinations may also occur, for example, nodular melanoma arising within a superficial spreading melanoma.

Melanoma is usually epithelial in origin ie, starting in the skin or, less often, mucous membranes. However, very rarely, melanoma can start in an internal tissue such as the brain (primary CNS melanoma) or the back of the eye.

Classification by age

Melanoma can also be classified according to its relationship with age.

Childhood melanomas (< 10 years of age)

Extremely rare (<4%)

Risk factors are genetic, environmental and iatrogenic or acquired immunosuppression

Infrequently associated with excessive sun exposure

Compared to melanoma in adults, they are more often amelanotic (flesh coloured, pink or red), nodular, bleeding and ulcerated.

May arise within giant congenital melanocytic naevi > 40 cm diameter

Often spitzoid melanoma type lacking conventional ABCD features (see below)

Early-onset melanomas

More common in women than men

The most common clinical subtype is [superficial spreading](#)

Associated with many melanocytic naevi

Tend to be seen on the lower extremity

Tend to have a BRAF V600E genetic mutation

Associated with intermittent sun exposure

Late-onset melanomas

More common in men than in women

The most common clinical subtype is [lentigo maligna](#)

Often occur on the head and neck

Associated with accumulated lifelong sun exposure

What are the clinical features of melanoma?

Melanomas can occur anywhere on the body, not only in areas that get a lot of sun. In New Zealand, the most common site in men is the back (around 40% of melanomas in men), and the most common site in women is the leg (around 35% of melanomas in women).

Although melanoma usually starts as a skin lesion, it can also grow on mucous membranes ([mucosal melanoma](#)), such as the lips or genitals. Occasionally it occurs in other parts of the body such as the eye, brain, mouth or vagina.

The first sign of a melanoma is usually an unusual looking [freckle](#) or [mole](#) and may itch or bleed. Melanomas may grow across the skin (known as the radial growth phase) or grow in depth (known as the vertical growth phase).

Melanoma may be detected at an early stage when it is only a few millimetres in diameter, but it may grow to several centimetres in diameter before it is diagnosed.

A melanoma may have a variety of colours including:

Tan, dark brown, black, blue, red and, occasionally, light grey.

Melanomas that are lacking pigment are called amelanotic melanoma.

There may be areas of regression that are the colour of normal skin, or white and scarred.

During its horizontal phase of growth, a melanoma is normally flat. As the vertical phase develops, the melanoma becomes thickened, raised, and palpable.

Some melanomas are itchy or tender. More advanced lesions may bleed easily or crust over.

Most melanomas have characteristics described by the ABCDE+EFG melanoma criteria or the Glasgow 7-point checklist.

The ABCDEFG of Melanoma

For [superficial melanomas](#) — ABCDE signs

- A: **A**symmetry of shape and colour
- B: **B**order irregularity, including smudgy or ill-defined margin
- C: **C**olour variation and change
- D: **D**ifferent (formerly diameter)
- E: **E**volving (enlarging, changing)

Melanomas may not conform to the 'ABCD' rule alone. For nodular melanomas, also consider the EFG signs

- E: **E**levated
- F: **F**irm to touch
- G: **G**rowing

See [ABCDE+EFG criteria](#).

Taking a thorough history is important, and any lesion that changes in size, shape, colour, or elevation for more than one month should be reviewed by a dermatologist or biopsied.

Glasgow 7-point checklist

Major features

- Change in size
- Irregular shape
- Irregular colour

Minor features

- Diameter >7 mm
- Inflammation
- Oozing
- Change in sensation

How do clinical features vary in differing types of skin?

White or pale skin colour is an independent but significant risk factor for melanoma across diverse ethnic groups. However, people of all skin colours with a family history of melanoma are at increased risk of developing melanoma due to a genetic predisposition.

In skin of colour, it can be harder to identify melanomas, their growth phase, and their pattern as the surrounding skin may mask or match the colour of the melanoma.

People with skin of colour tend to have:

- Thicker melanomas at diagnosis and higher mortality rates
- Significantly higher rates of melanomas in areas not exposed to the sun, including the subungual, palmar, and plantar surfaces (eg, [acral lentiginous melanoma](#) in Pacific Islanders, blacks, and Asians)
- Non-cutaneous melanomas (eg, [mucosal melanoma](#), [ocular melanoma](#)).

This topic is further discussed on the [melanoma of skin colour](#) page.

What are the complications of melanoma?

[Metastasis](#) and related systemic effects

Side effects from systemic or radiation therapy

Death

Complications due to surgery:

Wound infection

Inability to close

Dehiscence

Skin necrosis

Incomplete resection

Seromas, lymphoedema, and lymphoceles with node dissection.

How is melanoma diagnosed?

Melanoma may be suspected because of a lesion's clinical features or a history of change.

A thorough history and skin examination will be performed using the "[ugly duckling](#)" sign, ABCDE rule, and the Glasgow revised seven-point checklist (described above). This may be supported by [dermoscopy](#), [confocal microscopy](#), [total body photography \(mole mapping\)](#), and [adhesive patch genomic analysis](#), among other methods.

[Dermoscopy](#) — Some melanomas are extremely difficult to recognise clinically. The dermatoscopic appearance is helpful in the diagnosis of melanoma. Melanoma-specific criteria often include an atypical pigment network; brown-black dots/globules; multiple (5–6) colours asymmetrically distributed; blue-white veil; depigmentation; and irregular vascular pattern. Dermoscopy monitoring should only be considered for flat or slightly raised lesions, whereas any suspicious or nodular lesions should be excised.

[Confocal Microscopy](#) — Where available, reflectance confocal microscopy (RCM) may be useful for clinical and dermoscopic examination of suspected melanoma lesions. RCM is a live imaging technology that allows for instant viewing of the epidermis and papillary dermis with nearly histologic resolution. Areas of higher melanin concentration appear as bright areas on a confocal image. This technology is especially useful for identifying amelanotic or hypomelanotic melanomas, mapping surgical margins pre-operatively, and monitoring lesions over time.

[Photographic skin surveillance](#) — Where available, total body photography (TBP), eg, MoleMap, should be considered for high-risk individuals, particularly those with high naevus counts and dysplastic naevi. TBP provides a baseline for monitoring new lesions and changes in pre-existing naevi. While not all changed lesions need to be excised, if there is clinical or dermoscopic evidence for melanoma at any point, excision is recommended.

[Radiographic investigations](#) — Imaging, such as CT or PET, may be appropriate for staging or surveillance of melanomas that are at significant risk for distant metastases.

[Adhesive patch genomic analysis](#) — skin surface tape stripping is a non-invasive test that can be used on pigmented lesions to obtain their genomic signature. It can be used to assist in the diagnosis of melanoma.

Biopsy

Histopathology is required for the definitive diagnosis of melanoma.

Where possible, suspicious lesions should be surgically removed by [diagnostic excision](#) with a 2 mm clinical margin and upper subcutis for pathological examination. A partial (incisional) biopsy is best avoided but may be considered where complete excision is not feasible, eg, large lesions. [Nail biopsy](#) for suspected [melanoma of the nail](#) is discussed elsewhere.

The [pathological diagnosis of melanoma](#) can be very difficult. [Immunohistochemical stains](#) may help confirm melanoma and include S-100, SOX10, MART-1, HMB-45, MITF, tyrosinase and PRAME. Also, molecular techniques such as gene expression profiling and fluorescence in situ hybridisation (FISH), may aid in diagnosis.

If there is invasive melanoma, the pathologist will comment on:

Diagnosis of primary melanoma

Breslow thickness—the Breslow thickness is reported for invasive melanomas to the nearest 0.1 mm. It is measured vertically in millimetres from the top of the granular layer (or base of superficial ulceration) to the deepest point of tumour involvement. It is a strong predictor of outcome; the thicker the melanoma, the more likely it is to metastasise (spread).

Clark level of invasion—indicates the anatomic plane of invasion. Deeper Clark levels have a greater risk of metastasis. It is useful in predicting the outcome of thin tumours. It is less useful than Breslow thickness for thick tumours.

Level 1: In situ melanoma

Level 2: Melanoma has invaded the papillary dermis

Level 3: Melanoma has filled the papillary dermis

Level 4: Melanoma has invaded the reticular dermis

Level 5: Melanoma has invaded the subcutaneous tissue

Margins of excision—the normal tissue around a tumour

Mitotic rate—a measure of how fast the cells are proliferating

Presence of ulceration.

The report may also include comments about the cell type, growth pattern, invasion of blood vessels or nerves, inflammatory response, regression, associated in-situ disease and any associated naevus (original mole).

Staging

Melanoma staging means finding out if the melanoma has spread from its original site in the skin. Most melanoma specialists refer to the American Joint Committee on Cancer (AJCC) cutaneous melanoma staging guidelines (8th edition, 2018). In summary, the stages are:

Stage	Characteristics
Stage 0	In situ melanoma
Stage 1	Thin melanoma 2 mm in thickness
Stage 2	Thick melanoma > 2 mm in thickness, or > 1mm thickness with ulceration

Stage	Characteristics
Stage 3	Melanoma spread to involve local lymph nodes
Stage 4	Distant metastases have been detected

What is the differential diagnosis for melanoma?

[Benign melanocytic naevi \(moles\)](#)

Pigmented [basal cell carcinoma](#) (the most common skin cancer in whites, Asians, and Hispanics)

[Squamous cell carcinoma](#) (the most common skin cancer in blacks and Indians)

Pigmented [actinic keratosis](#)

[Seborrheic keratosis](#)

[Dermatofibroma](#)

[Pyogenic granuloma](#)

[Postinflammatory hyperpigmentation](#)

[Keloid scars](#)

[Cherry haemangioma](#)

What is the treatment for melanoma?

Overview

A dermatologist and oncologist may both be involved to provide a recommended treatment option based on the melanoma stage and other factors such as age and general health.

[Surgery](#) is the most common treatment for early-stage (Stage 0, I or II) melanoma. If caught early, 90% of melanomas can be cured with simple surgery alone.

More advanced melanomas (Stage III or IV) may require a combination of treatments, including surgery, drug therapy, and [radiation therapy](#). All melanoma patients with distant metastases should be reviewed by a multidisciplinary team to ensure an optimal treatment combination.

Melanoma therapy is rapidly evolving with the frequent availability of new and more effective treatments. Access to these new treatments is dependent on the results of clinical trials and approval by government bodies. *For an up-to-date summary of therapies available, please refer to your local guideline such as the [Australian Cancer Council clinical practice guidelines for the diagnosis and management of melanoma](#).*

Specific measures

Wide local excision

Following confirmation of the diagnosis, [wide local excision](#) is carried out at the primary melanoma site. The extent of surgery depends on the thickness of the melanoma and its site.

Margins recommended in New Zealand (2013):

Melanoma in situ: 5–10 mm

Melanoma < 1 mm: 10 mm

Melanoma 1–2 mm: 10–20 mm

Melanoma > 2 mm: 20 mm

Australian Clinical Practice Guidelines for the diagnosis and management of melanoma (updated 2018), recommend, where possible:

Melanoma in situ: 5 mm, and wider margins if appropriate

Melanoma < 1 mm: 10 mm

Melanoma 1–2 mm: 10 – 20 mm

Melanoma 2–4 mm: 10 – 20 mm

Melanoma > 4 mm: 20 mm

Systemic therapy

If the melanoma is widespread, surgical treatment is not always successful in eradicating cancer. Some patients may be offered new or experimental treatments. Currently, there are two main types of drug therapy used to treat melanoma:

Targeted therapy

BRAF inhibitors: [dabrafenib](#) and [vemurafenib](#)

MEK inhibitors: [trametinib](#)

Combination BRAF and MEK inhibitors: dabrafenib

C-KIT inhibitors: [imatinib](#), [nilotinib](#)

Immunotherapy/immune-modulating therapy

PD-1 antagonist: [pembrolizumab](#) and [nivolumab](#)

PD-L1: [atezolizumab](#)

CTLA-4 antagonist: [ipilimumab](#)

LAG-3 inhibitor: [relatlimab](#)

[Interleukin-2 \(IL-2\)](#)

[Interferon alfa 2b](#)

Chimeric antigen receptor T cell therapy (CAR-T)

[Imiquimod](#)

Oncolytic virus – [Talimogene laherparepvec \(Imlygic\)](#)

For a more detailed summary of the immunotherapy agents currently available, see the [Cancer Research Institute](#) website.

Chemotherapy is rarely used in Australia and New Zealand for melanoma management.

Radiation therapy

[Radiation therapy](#) is a localised treatment that uses high-energy radiation to kill cancer cells. It may be given on its own (when the patient has a melanoma too widespread for surgery or is unfit for surgery), after surgery (particularly when there is a high risk of recurrence) or as a combination therapy.

Radiation therapy should be considered in patients with a single or small number of brain metastases, painful bone metastases, problematic skin, soft tissue or nodal metastases that have not responded to systemic therapy. This may help relieve symptoms from the metastases.

Should the lymph nodes be removed?

In Australia and New Zealand, it is recommended that lymphatic mapping with a [sentinel node biopsy](#) is performed for melanomas thicker than 1 mm or where the melanoma is greater than 0.75 mm with other high-risk pathological features. However, while the biopsy may help in staging cancer and directing the use of adjuvant therapies, it does not offer any survival advantage.

When the sentinel node is removed it is assessed for the presence of malignant cells, which may indicate melanoma spread to other body parts. In the past, a positive sentinel node biopsy required a [lymph node dissection](#) to remove all the lymph nodes in the area. However, this is no longer the preferred treatment. Patients may choose to have the procedure to reduce the risk of lymph node field relapse.

What happens at follow-up after a melanoma diagnosis?

Follow-up after a melanoma diagnosis is required to:

- Detect recurrence and metastasis ([metastatic melanoma](#)) early

- Diagnose a new primary melanoma at the first possible opportunity. A second invasive melanoma occurs in 5–10% of melanoma patients, and a new [melanoma in situ](#) is diagnosed in more than 20% of melanoma patients.

The current Cancer Council Australia and Melanoma Institute Australia (2022) Clinical Guidelines make the following recommendations for follow-up for patients with invasive melanoma:

- Skin [self-examination](#) and [sun-smart behaviour](#) education

- Routine skin checks by the patient's preferred health professional

- Follow-up intervals:

 - Stage I: follow-up annually for 10 years

 - Stage IIA: every 6 months for 2 years, then annually for 8 years

 - Stage IIB and IIC: every 3 to 4 months for 2 years, every 6 months during year 3, then annually for 5 years.

 - Stage IIIA–C: every 3 months for 2 years, every 6 months during year 3, then annually for 5 years.

- Individual patient needs should be considered before an appropriate follow-up is offered

- Provide education and support to help the patient adjust to their illness.

The follow-up appointments may be undertaken by the patient's general practitioner and specialist.

Follow-up appointments may include:

- Feel for the regional lymph nodes

- General skin examination

- Check of the scar where the primary melanoma was removed — including visual inspection and palpation

- Full physical examination

- Sequential TBP and dermoscopy monitoring of concerning melanocytic lesions in those with many melanocytic naevi or atypical melanocytic naevi.

In those with more advanced primary disease, follow-up may include:

- Blood tests: such as LDH, S100B

- Imaging: ultrasound, X-ray, CT, MRI, and FDG-PET scans.

Most tests are not worthwhile for patients with stage 1 or 2 melanoma unless there are signs or symptoms of disease recurrence or metastasis. No tests are necessary for healthy patients who have remained well for five years or longer after the removal of their melanoma.

How do you prevent melanoma?

Preventative measures involve addressing risk factors such as exposure to UV radiation, eg, wearing [protective clothing](#), using [sunscreen](#) (SPF 50), and avoiding [tanning beds](#). For more information, see [skin cancer](#).

What is the outcome of melanoma?

Melanoma in situ is cured by excision because it has no potential to spread around the body.

The risk of spread and ultimate death from invasive melanoma depends on several factors, including anatomic location, pathologic factors, and mutation status. However, the main factor is the Breslow thickness of the melanoma at the time it was surgically removed.

Metastases are rare for melanomas < 0.75 mm in size, and the risk associated with tumours 0.75–1 mm thick is about 5%. The risk steadily increases with thickness so that melanomas > 4 mm have a risk of metastasis of about 40%.

For images, see the following links:

[Superficial spreading melanoma images](#)

[Nodular melanoma images](#)

[Amelanotic melanoma images](#)

[Lentigo maligna melanoma images](#)

[Desmoplastic melanoma images](#)

[Melanoma in situ images](#)

[Metastatic melanoma images](#)

